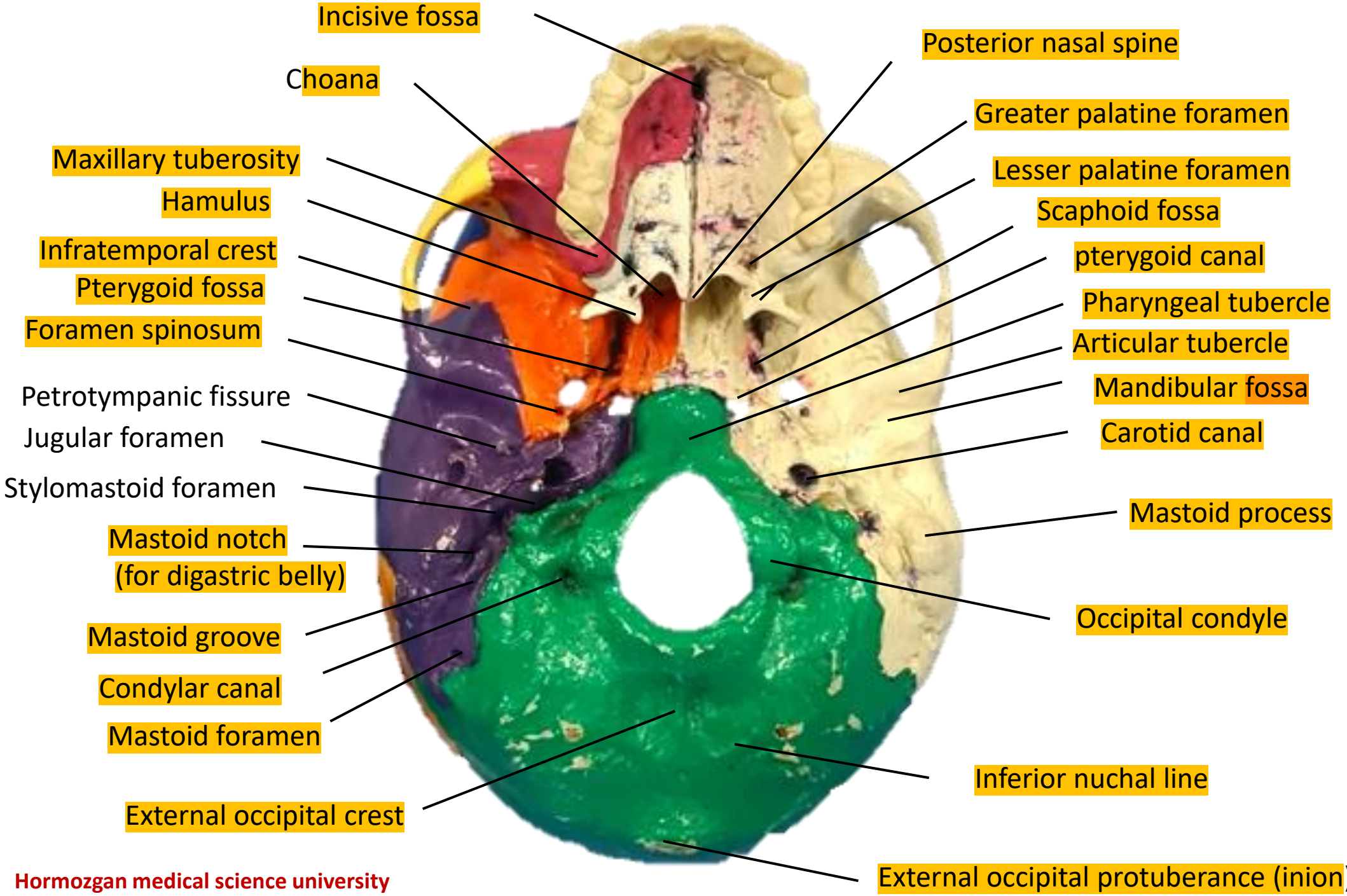
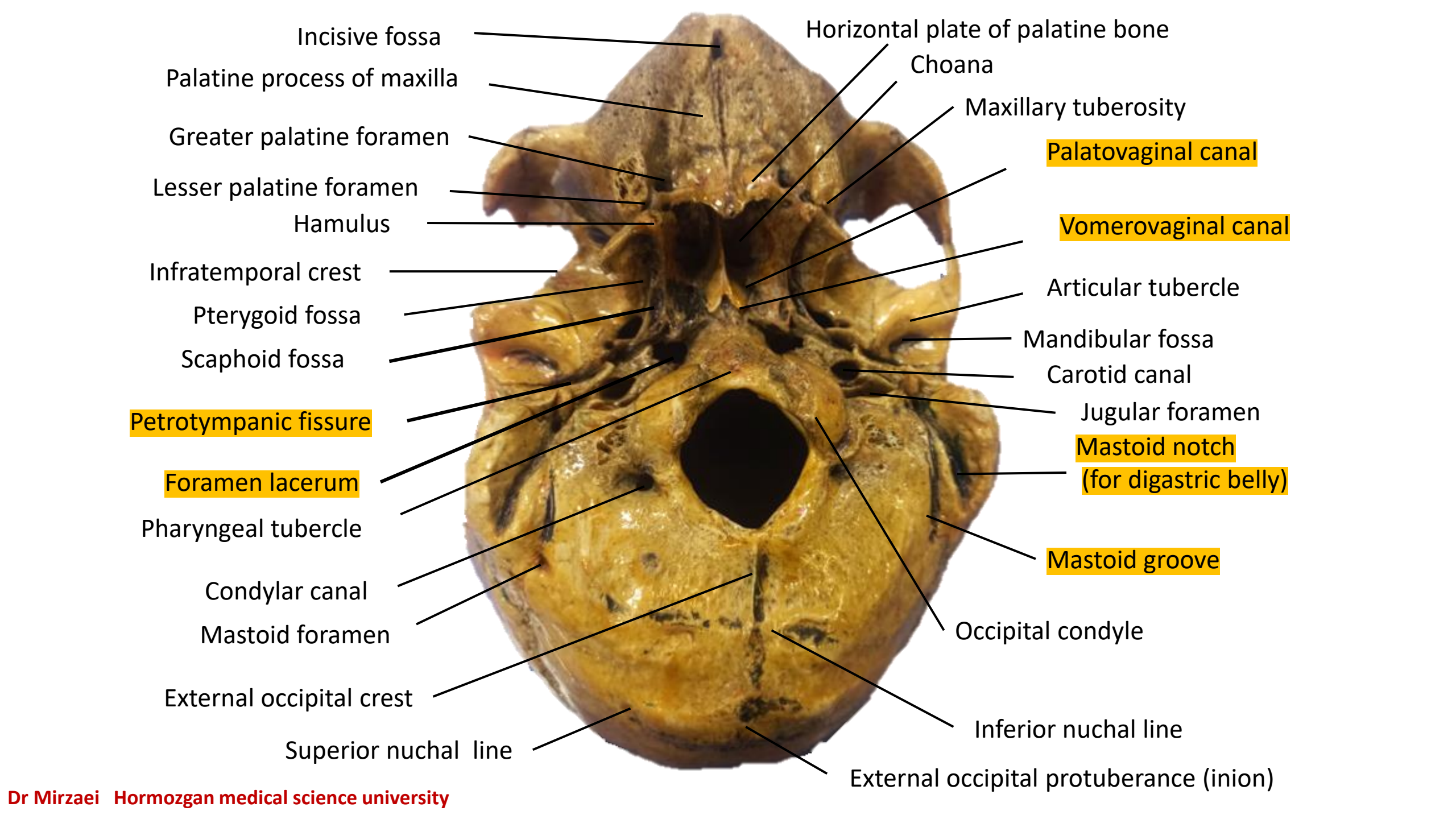

بسم الله الرحمن الرحیم

Fourth session of practical anatomy

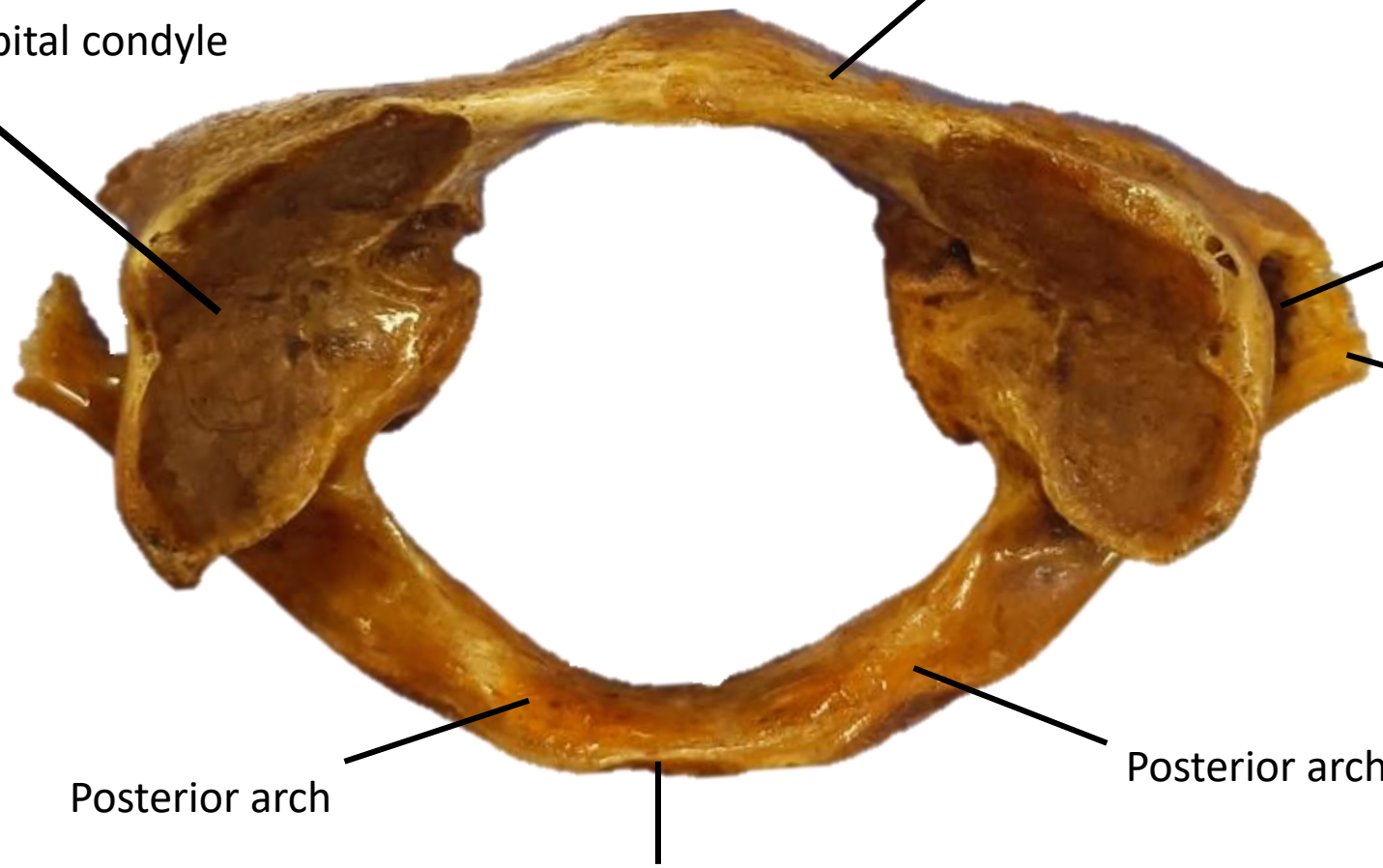
- **External (inferior) view of the base of the skull**
- **Neck vertebrae**


Incisive fossa
Choana
Maxillary tuberosity
Hamulus
Infratemporal crest
Pterygoid fossa
Foramen spinosum
Petrotympanic fissure
Jugular foramen
Stylomastoid foramen
Mastoid notch
(for digastric belly)
Mastoid groove
Condylar canal
Mastoid foramen
External occipital crest
Posterior nasal spine
Greater palatine foramen
Lesser palatine foramen
Scaphoid fossa
pterygoid canal
Pharyngeal tubercle
Articular tubercle
Mandibular fossa
Carotid canal
Mastoid process
Occipital condyle
Inferior nuchal line
External occipital protuberance (inion)

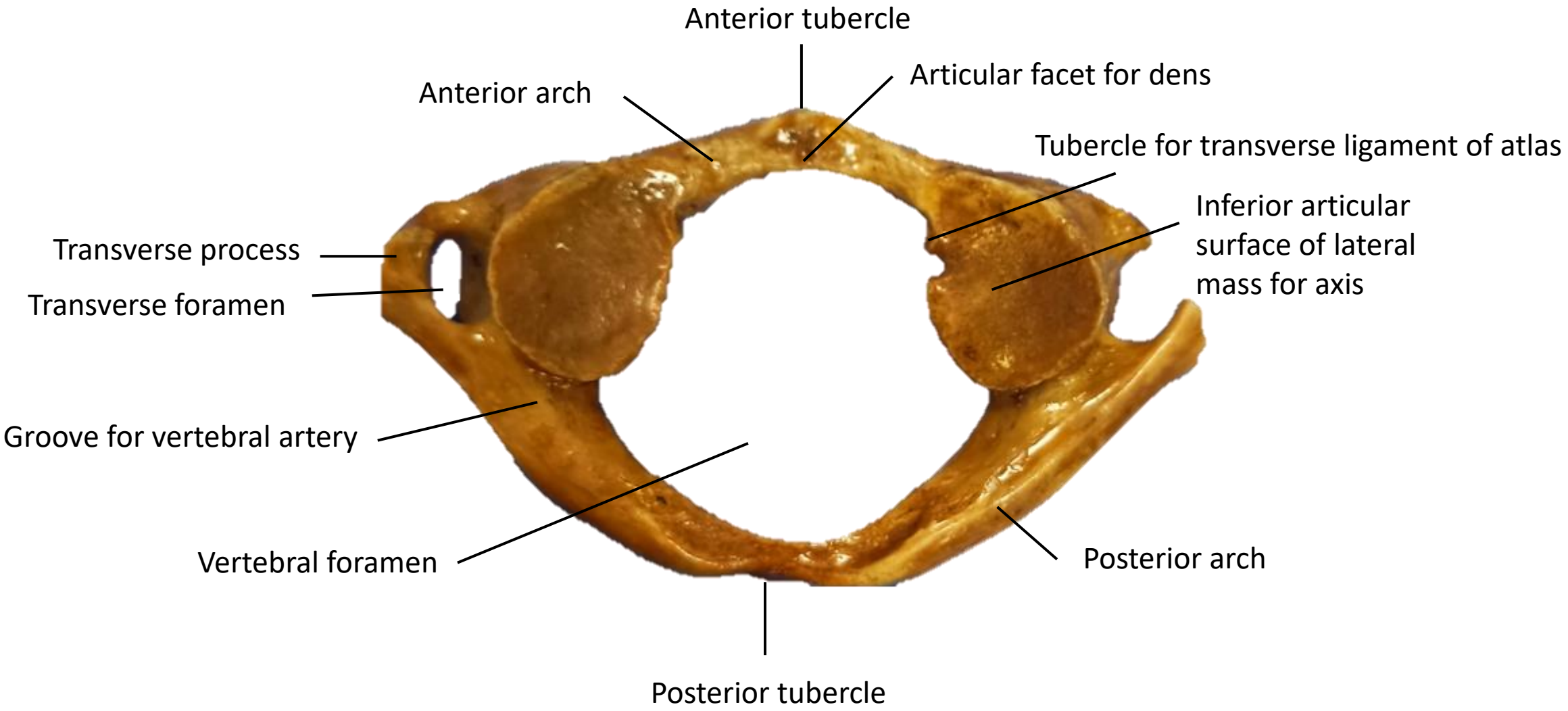

Incisive fossa
Choana
Greater palatine foramen
Lesser palatine foramen
Infratemporal crest
Hamulus
Pterygoid fossa
Petrotympanic fissure
Pharyngeal tubercle
Stylomastoid foramen
Mastoid notch(for digastric belly)
Mastoid groove
Occipital condyle
External occipital crest
Superior nuchal line
Palatine process of maxilla
Horizontal plate of palatine bone
Maxillary tuberosity
Posterior nasal spine
Scaphoid fossa
Foramen ovale
Foramen spinosum
Carotid canal
Stylomastoid foramen
Jugular foramen
Condylar canal
Inferior nuchal line
External occipital protuberance (inion)


Incisive fossa
Palatine process of maxilla
Greater palatine foramen
Lesser palatine foramen
Hamulus
Infratemporal crest
Pterygoid fossa
Scaphoid fossa
Petrotympanic fissure
Foramen lacerum
Pharyngeal tubercle
Condylar canal
Mastoid foramen
External occipital crest
Superior nuchal line
Horizontal plate of palatine bone
Choana
Maxillary tuberosity
Palatovaginal canal
Vomerovaginal canal
Articular tubercle
Mandibular fossa
Carotid canal
Jugular foramen
Mastoid notch
(for digastric belly)
Mastoid groove
Occipital condyle
Inferior nuchal line
External occipital protuberance (inion)

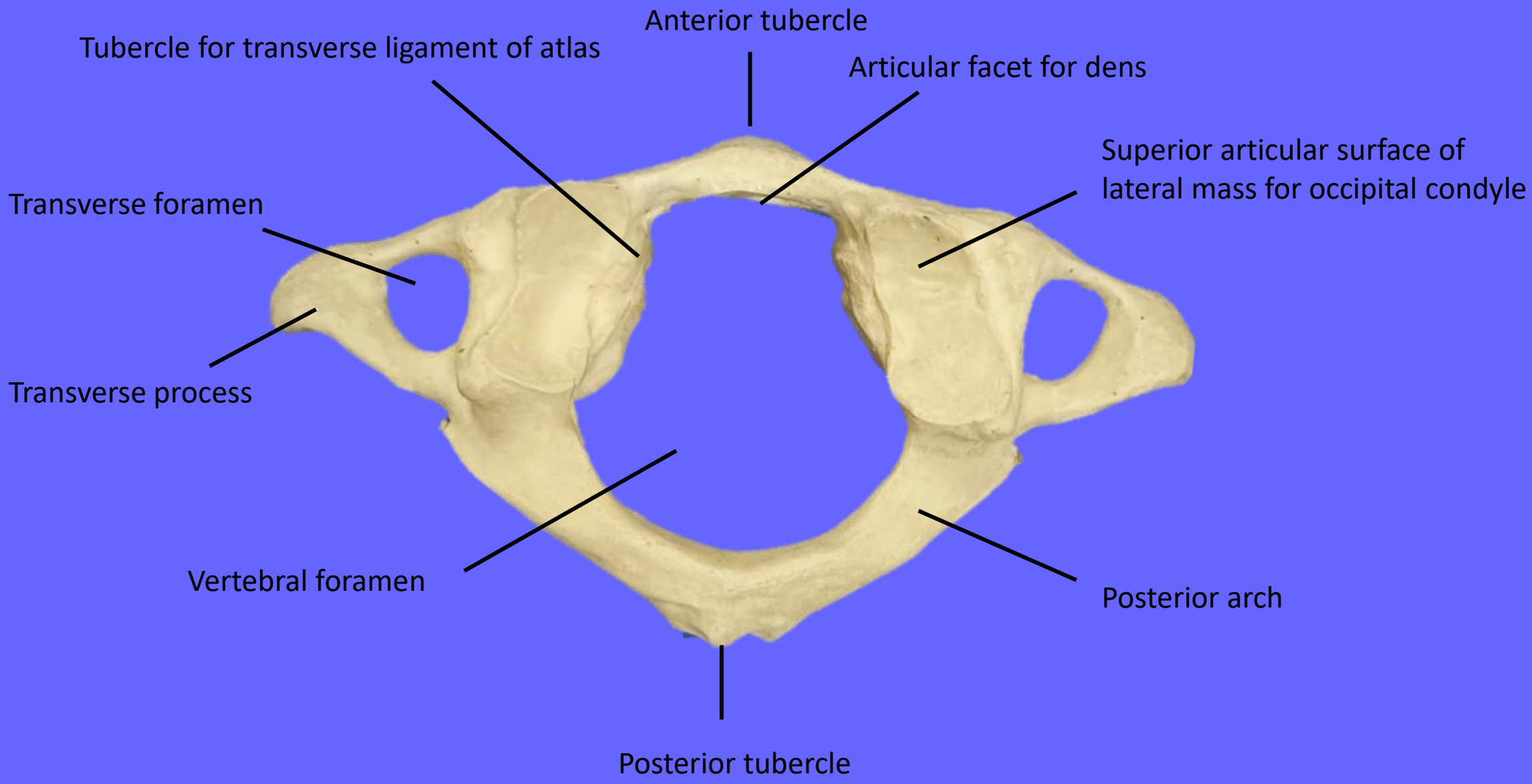
C1, superior view



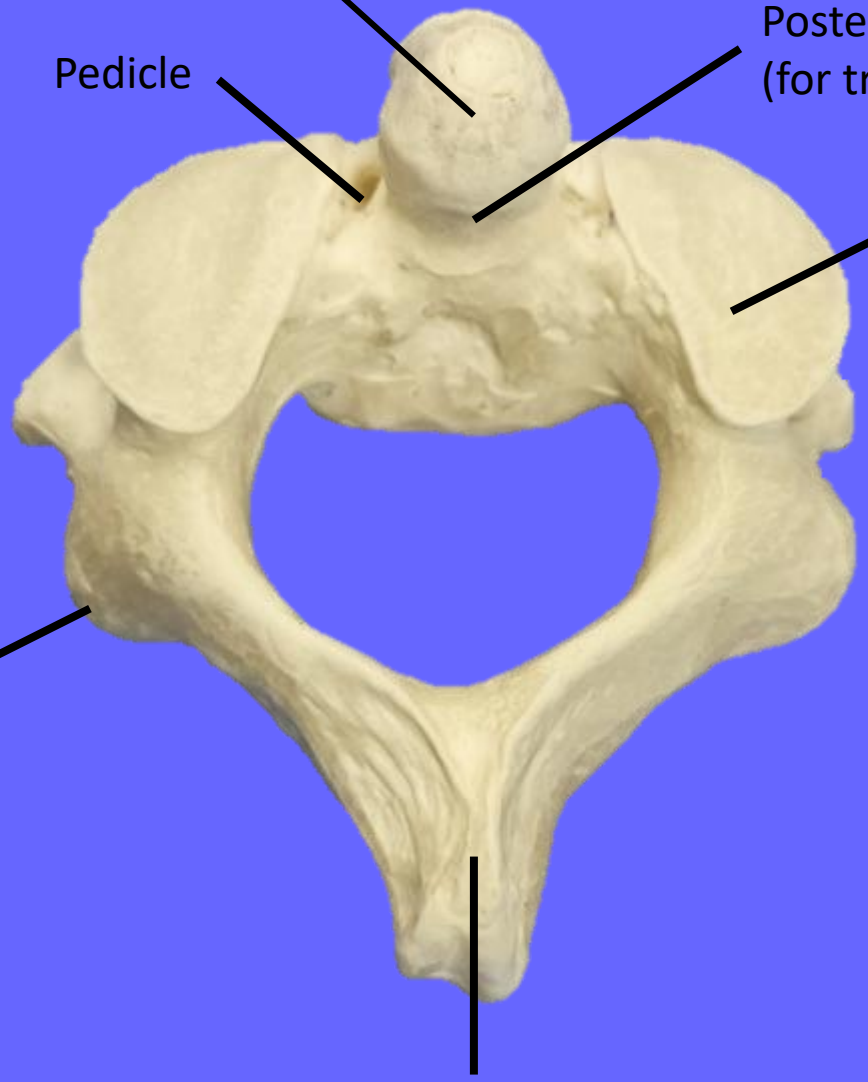
C1, inferior view



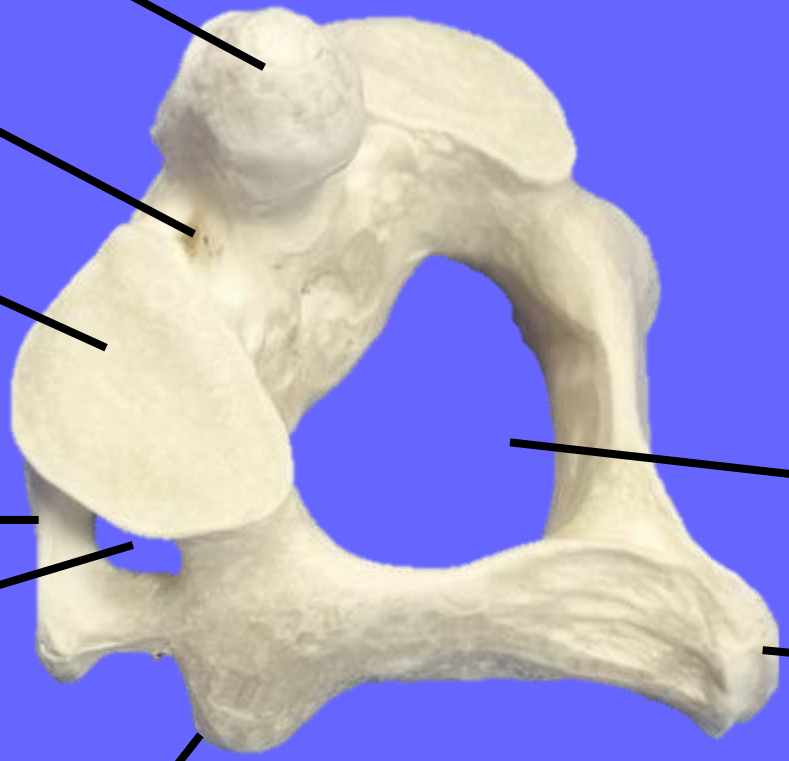
C1, superior view



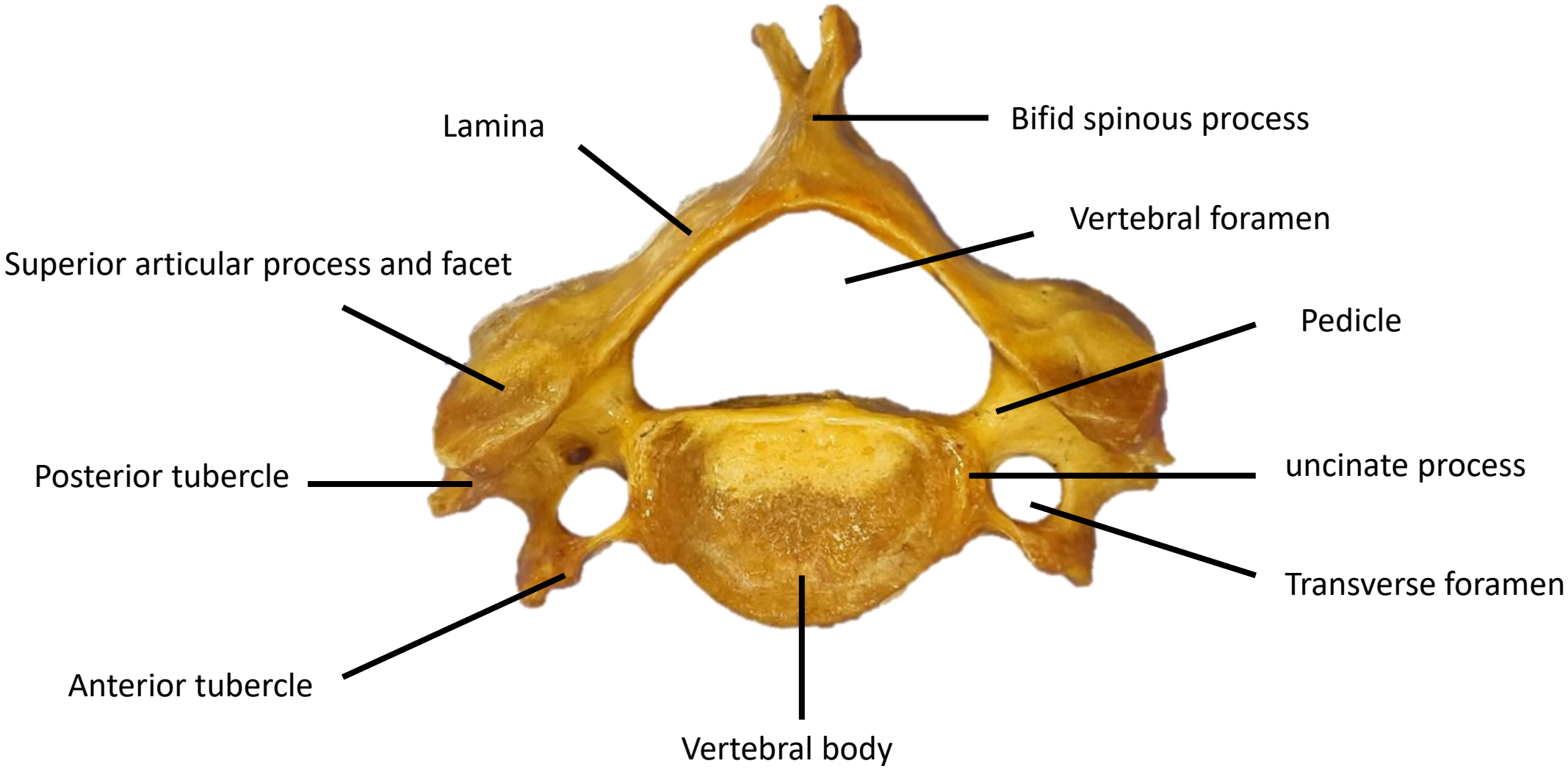
C2


Dens
Pedicle
Posterior articular facet
(for transverse ligament of atlas)
Superior articular facet
for atlas
Inferior articular process
Spinous process

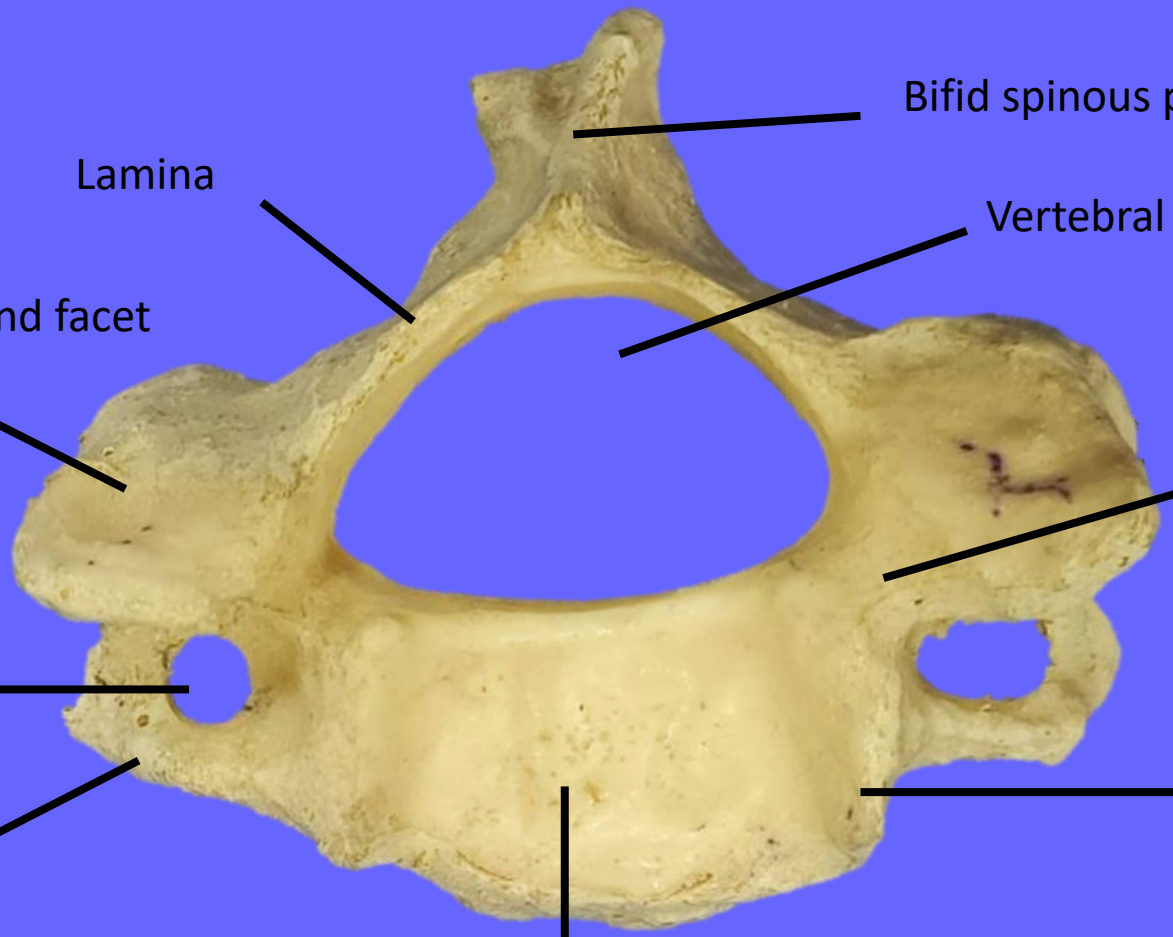
C2


Dens
Pedicle
Superior articular facet for atlas
Transverse process
Transverse foramen
Inferior articular process
Vertebral foramen
Spinous process

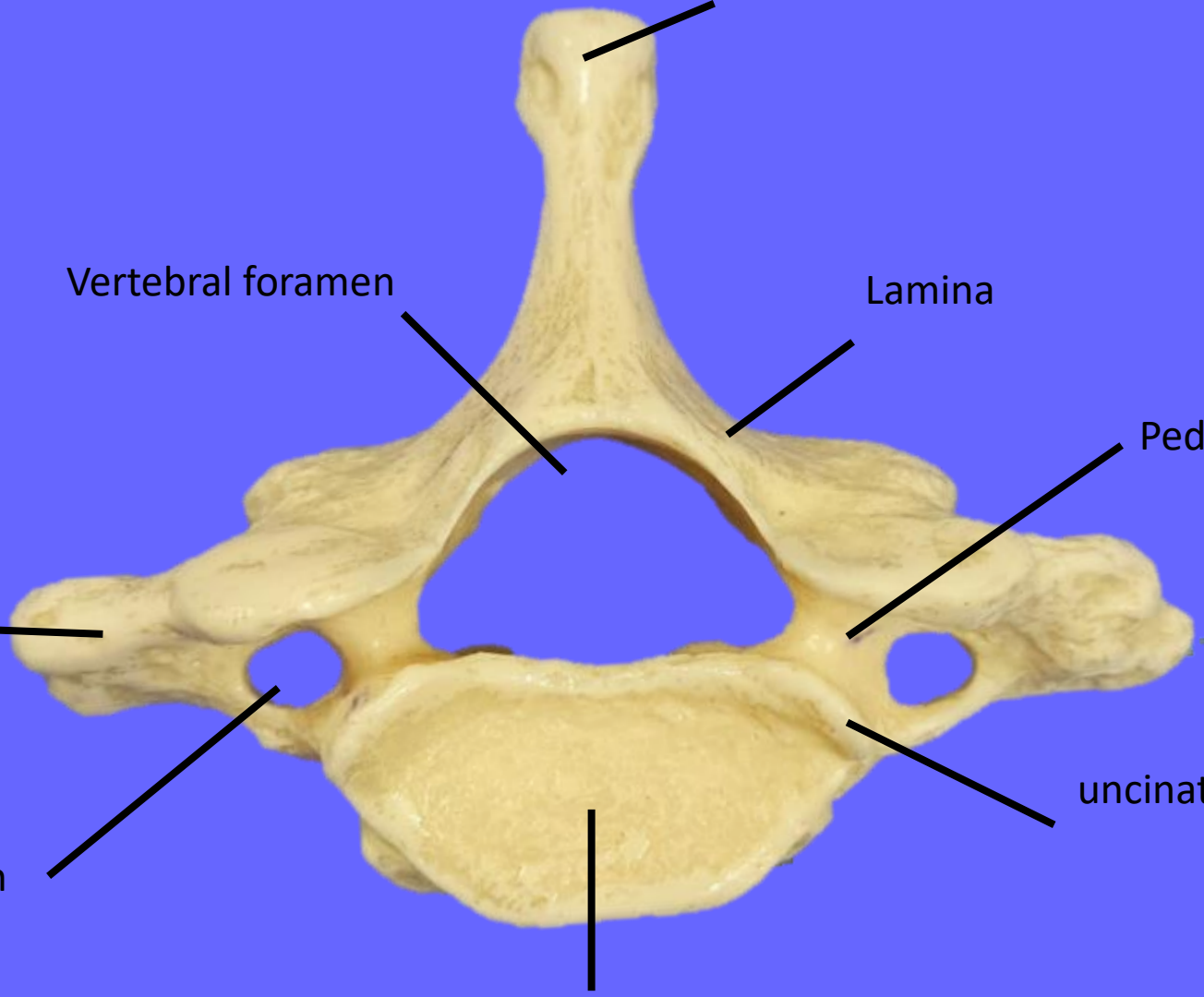
C4


Lamina
Bifid spinous process
Vertebral foramen
Superior articular process and facet
Pedicle
Posterior tubercle
uncinate process
Transverse foramen
Anterior tubercle
Vertebral body

C4


Bifid spinous process
Lamina
Vertebral foramen
Superior articular process and facet
Pedicle
Transverse foramen
uncinate process
Anterior tubercle
Vertebral body

C6


Spinous process
Vertebral foramen
Lamina
Pedicle
transverse process)
uncinate process
Transverse foramen
Vertebral body